Right Ventricular Delay: ECG Morphology Examples

Example 1

Before Sodium Bicarbonate Bolus



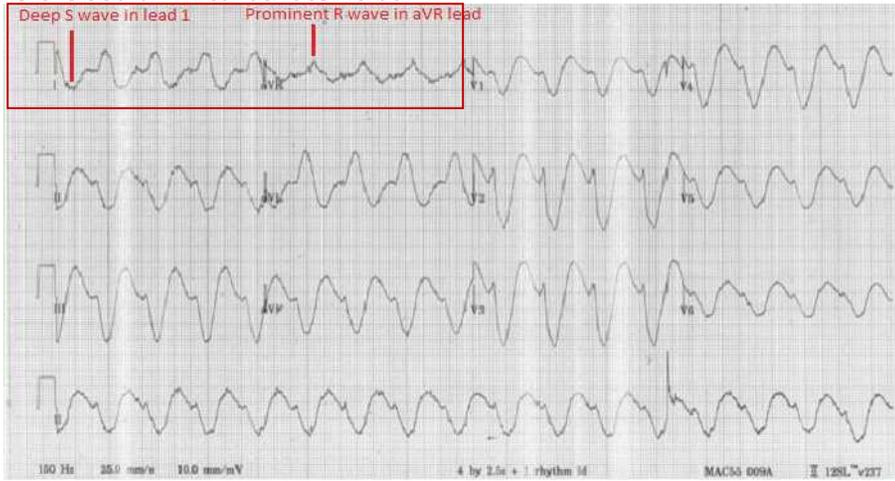

After Sodium Bicarbonate Bolus



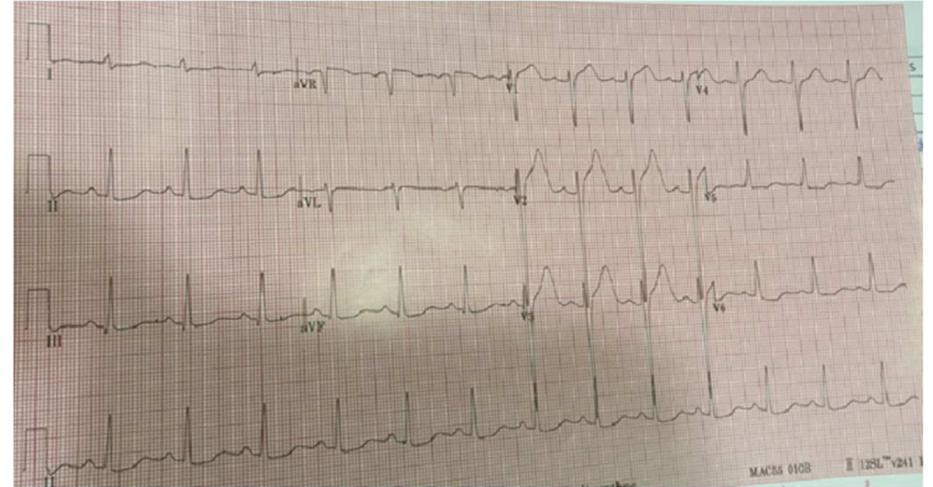

Example 2



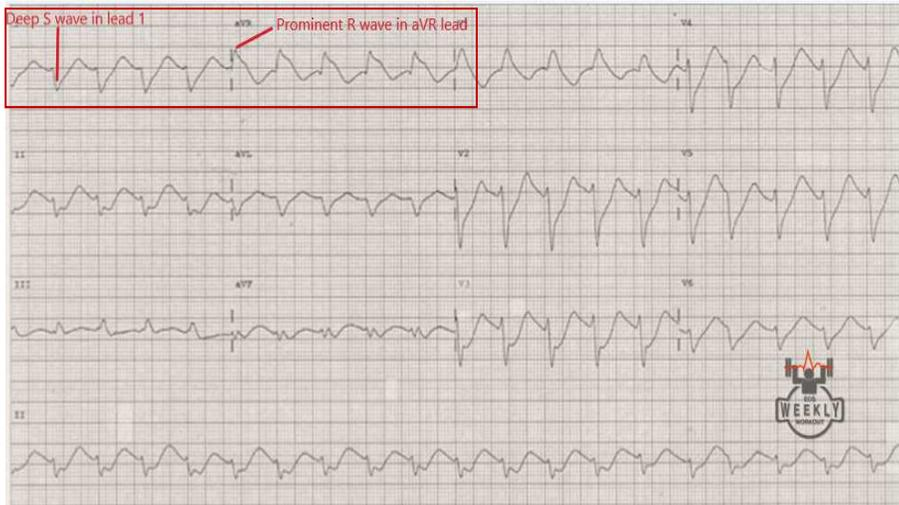

Example 3

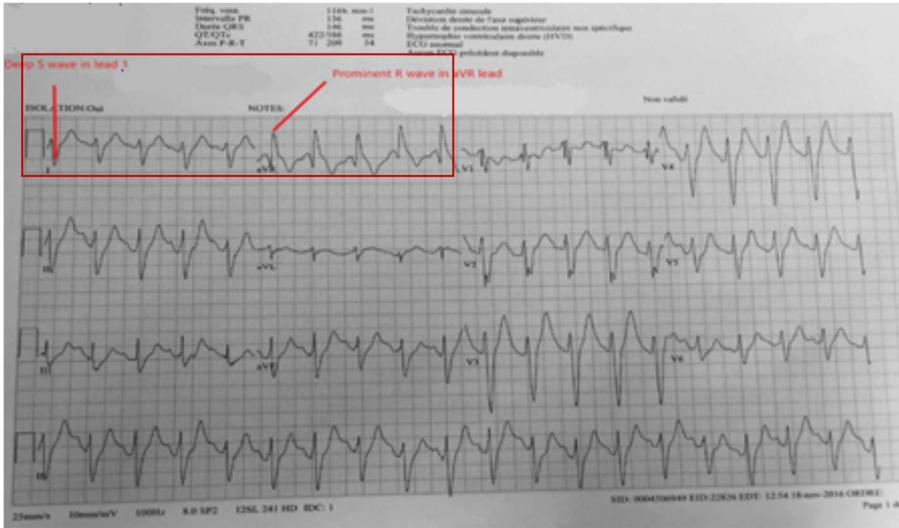

Example 4

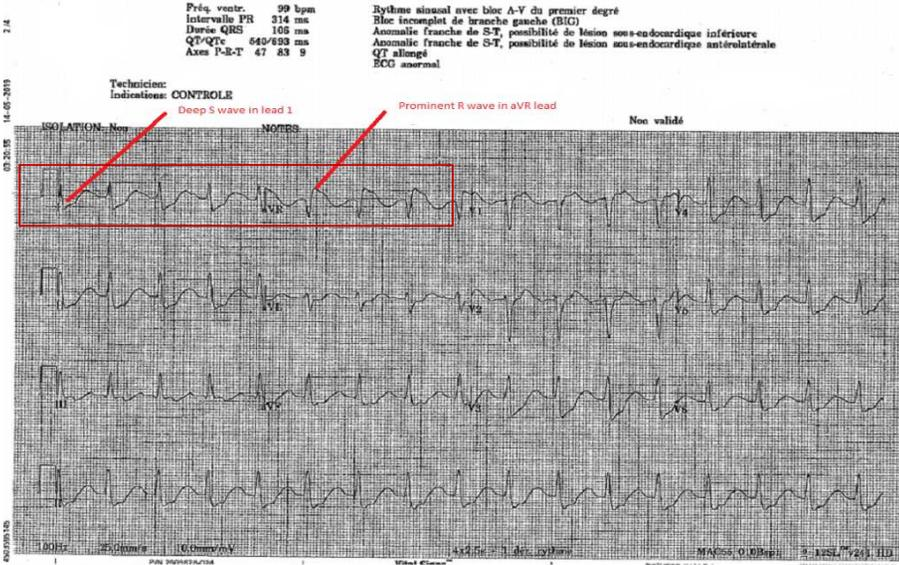

Example 5

Before Sodium Bicarbonate Bolus



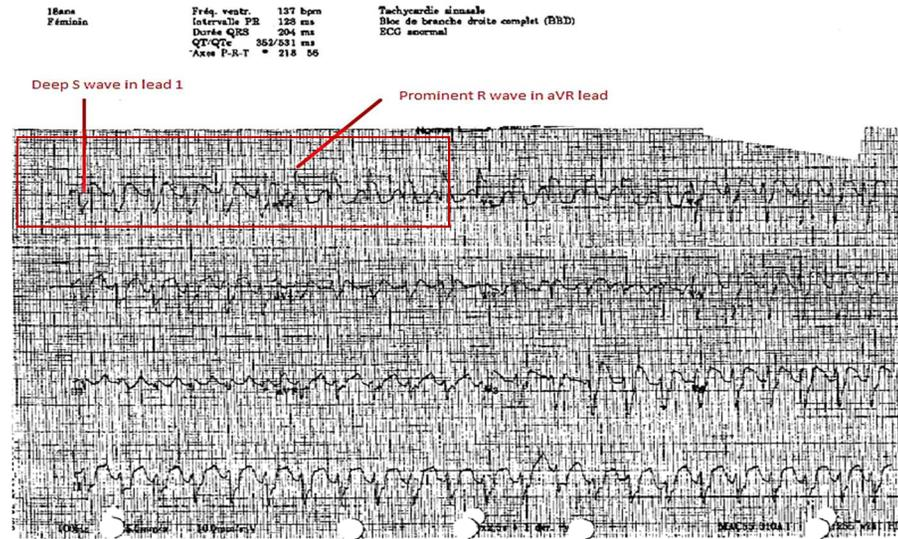

After Sodium Bicarbonate Bolus



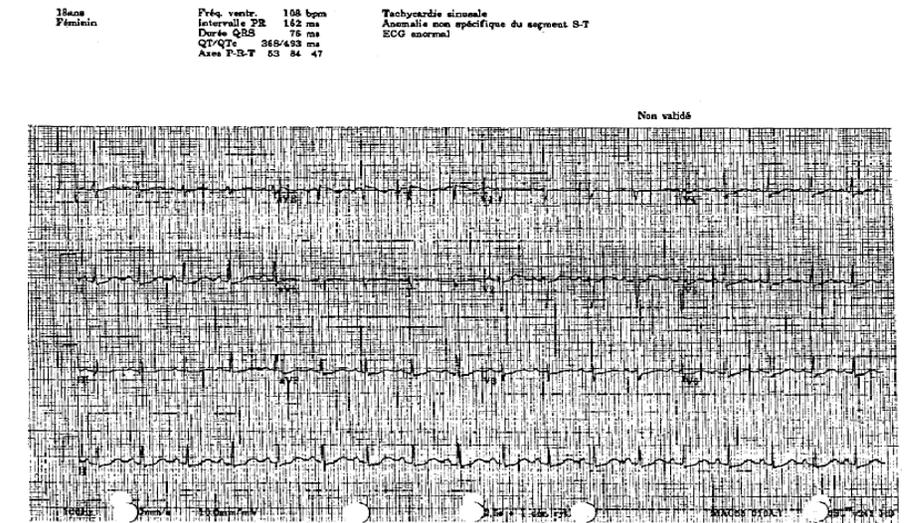

Example 6



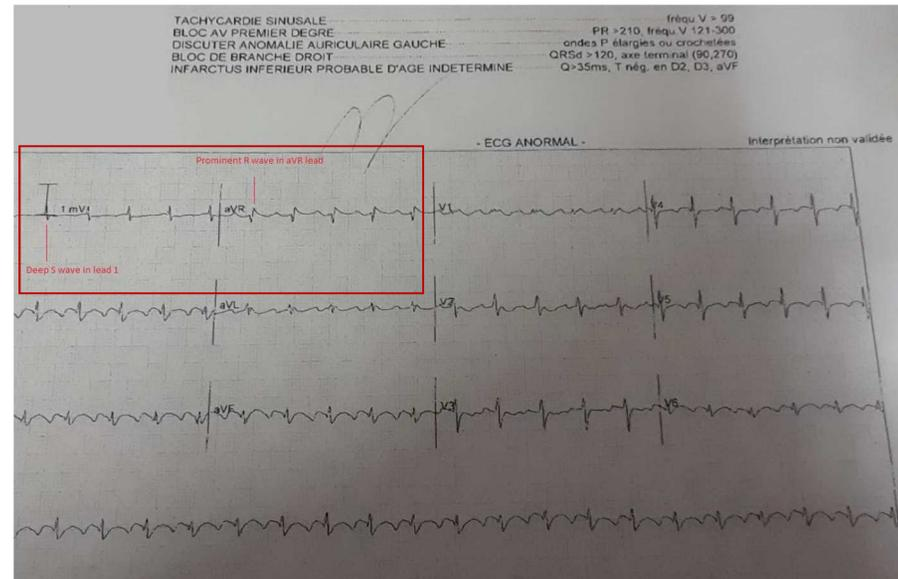

Example 7

