Retard ventriculaire droit : exemples de morphologies d'ECG

Exemple 1

Avant administration de bolus de bicarbonate de sodium



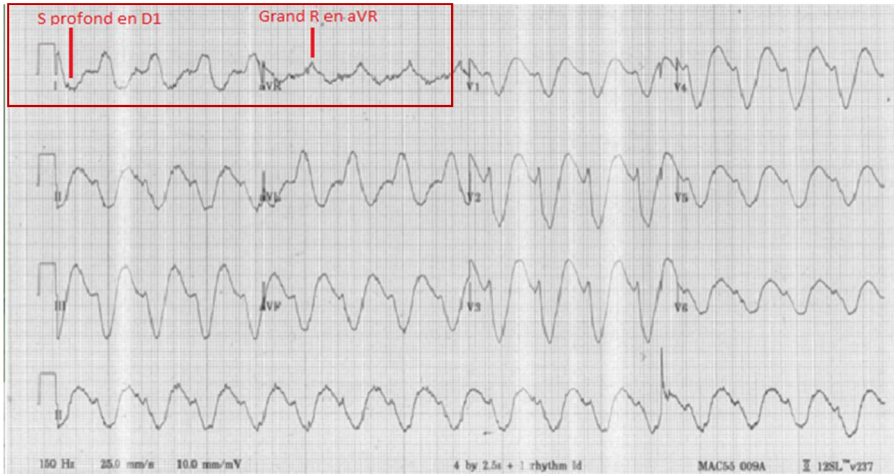

Après administration de bolus de bicarbonate de sodium



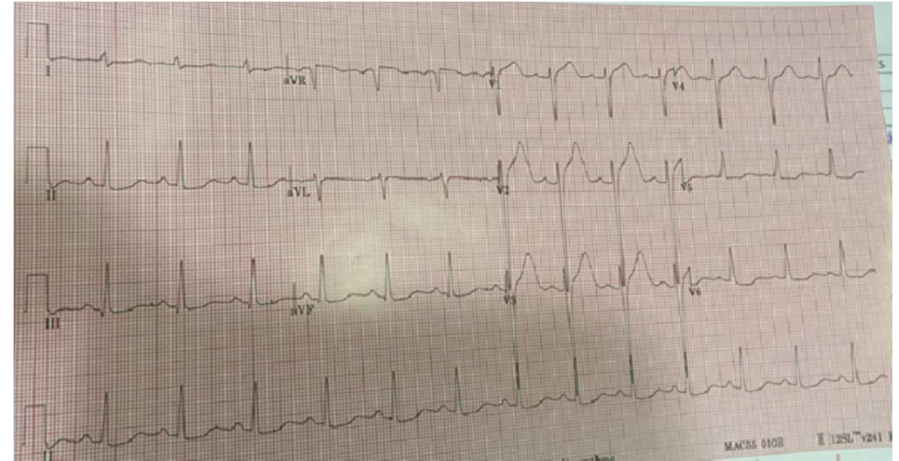

Exemple 2



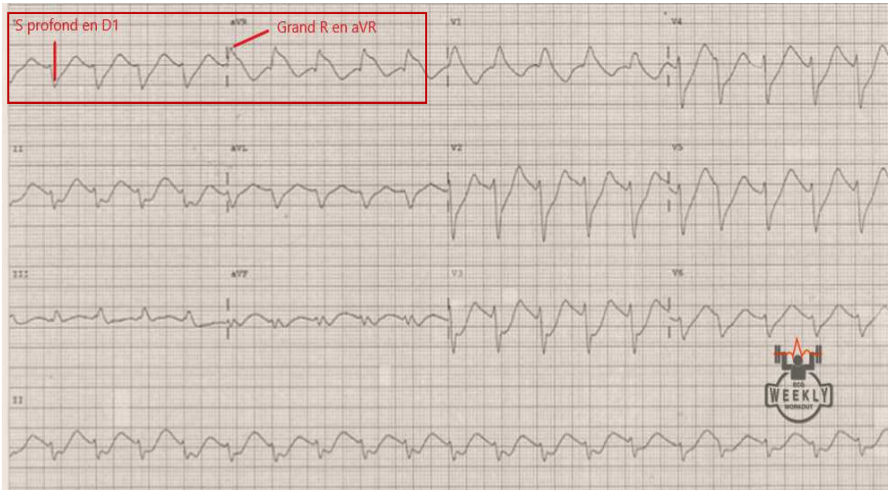

Exemple 3

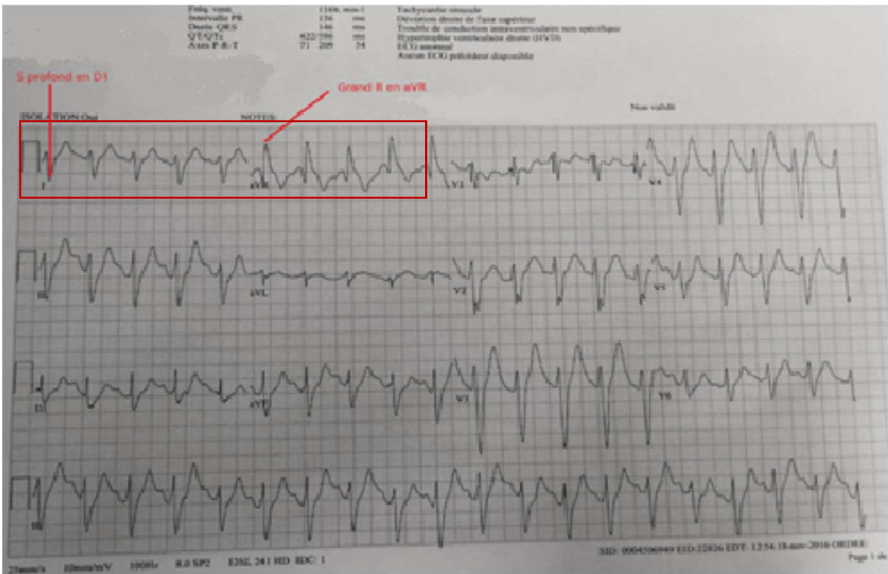

Exemple 4

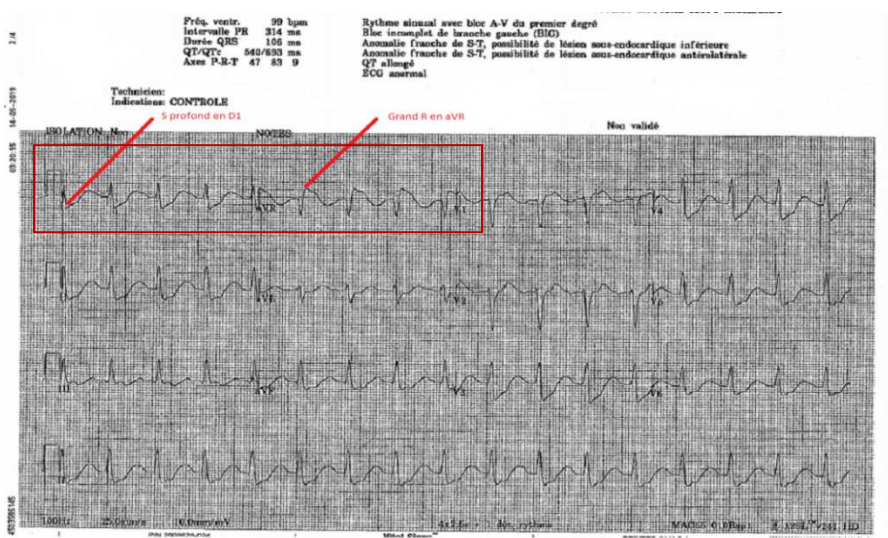

Exemple 5

Avant administration de bolus de bicarbonate de sodium



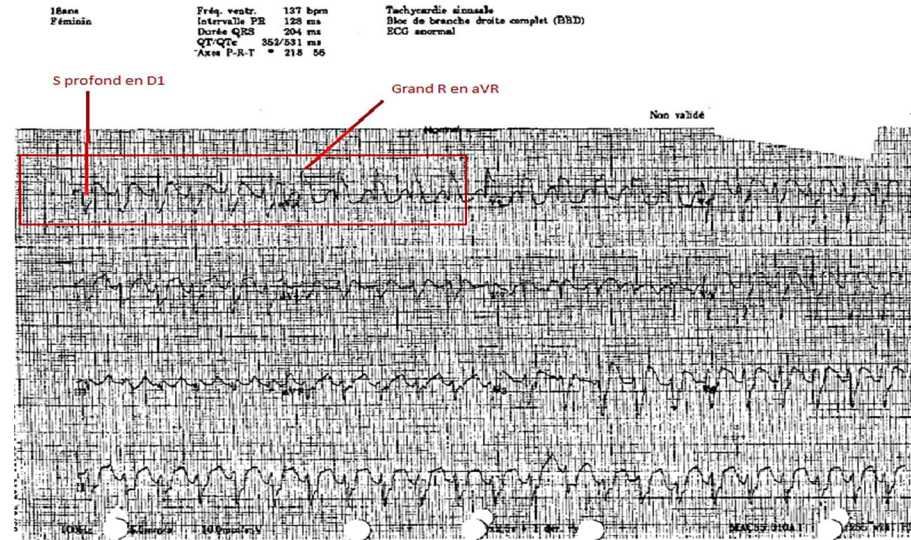

Après administration de bolus de bicarbonate de sodium



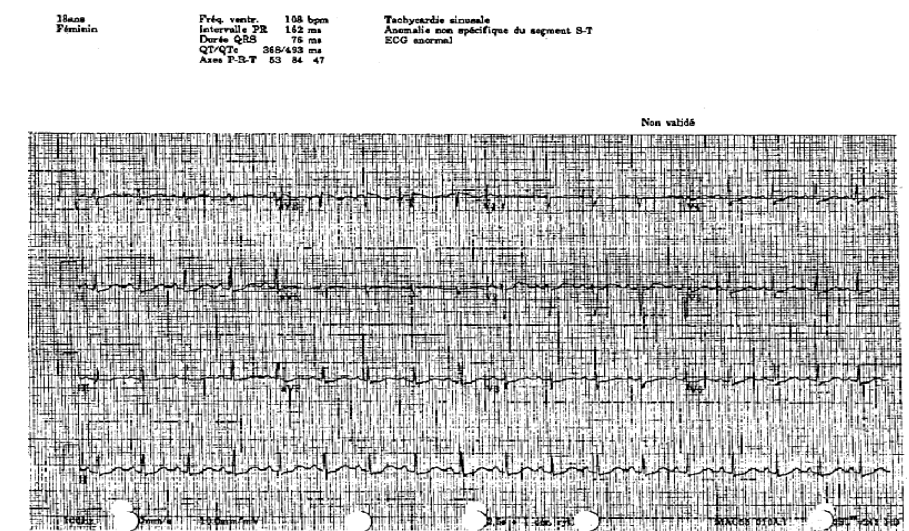

Exemple 6



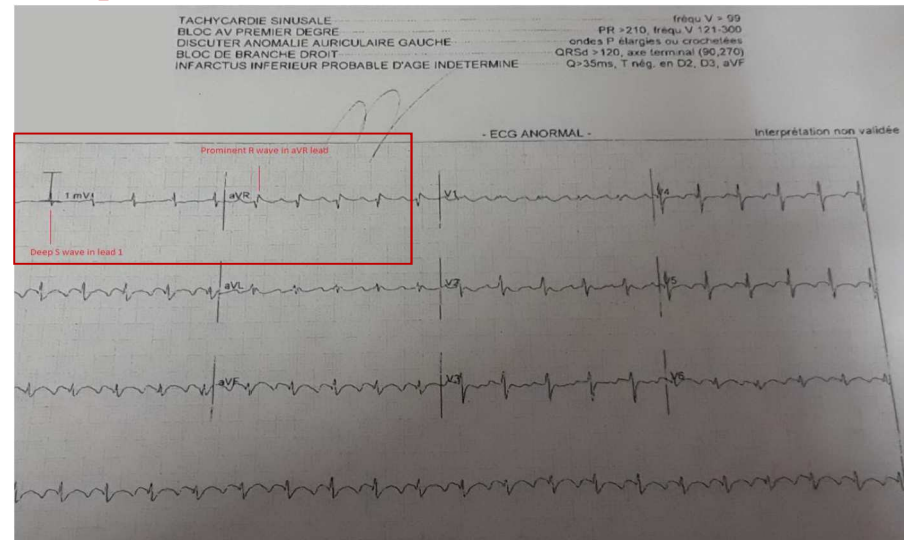

Exemple 7

